

Body MR protocols (MCR)

When reaching out to the rads with questions, if possible, Please always include MRN or link of the case on PACS chat if it is applicable, because many times, answers are specific to that particular patient.

Updates Feb 2025:

- Scrotum/testes: FOV updated in the document; need smaller FOV- plz see the protocol for details
- MR chest: Plz call rad before the study on what to focus and after the study (before letting the patient go) to see if images are adequate
- MR pelvis (placenta protocol): plz see the full protocol.

General Updates for October 2025

- MR urogram: axial T2 non fat sat (NOT axial T1 non fat sat); diffusion should include both abd and pelvis; precon LAVA/VIBE should be both abdomen and pelvis; coronal post con should include bladder as well, prefer bladder coverage over liver
- **Any study with indication of palpable lump/mass, please ALWAYS place surface marker on at least two sides of the palpable finding.**
- Vaginal gel for all GYN cancer (cervical or vaginal or endometrial cancer)1
- MRI chest: no need to do candy-cane view by default; ALL chest MRI would benefit from discussion with the rads (exam can be shorter and can run important sequences earlier to decrease artifact), if feasible; so discussion is highly encouraged.

General Updates for July 2024

- All enterography in SUPINE position, NOT prone.
- Please send subtractions for all studies including MR pelvis
- Add T1 fat sat axial small FOV and T2 axial non-fat sat pre-contrast small FOV for MR pelvis if the indication is endometriosis (small FOV should be coverage similar to prostate MRI)
- MR pelvis-fibroid: should also have AXIAL precon T1 fat sat (LAVA/VIBE)
- Will start iron quantification sequences (in process, update in near future)

General Updates for March 2024

- Add T2 sagittal to renal protocol (some sites already doing this)
- Add NON fat sat axial T2 (not FIESTA) to enterography protocol (some sites already doing this)
- Please send subtractions

General Updates for January 2024

- Add T2 sagittal to renal protocol (some sites already doing this)
- Add NON fat sat axial T2 to enterography protocol (some sites already doing this)

Protocols

- [Abdomen/Pelvis](#)
- [Abdomen- Liver](#)
 - Post-treatment
 - Cholangiocarcinoma
 - Eovist
- [Abdomen- Pancreas](#)
- [Abdomen- Adrenals](#)
- [Abdomen- Kidneys](#)
- [Abdomen- Appendicitis \(pregnancy\)](#)
- [MRCP](#)
- [Abdomen + MRCP](#)
- [Abdomen without contrast](#)
- [Enterography](#)
- [Pelvis-Rectum](#)
- [Pelvis- Anal fistula](#)
- [Prostate](#)
- [Pelvis- Penile or Scrotum/testicles](#)
- [Pelvis- Routine](#)
- [Pelvis- placenta](#)
- [Pelvis- Fibroids or Uterine Anomaly](#)
- [Pelvis- Cervical, vaginal, endometrial cancer](#)
- Pelvis- pelvic floor or Defecogram
- [Pelvic congestion](#)
- [Pelvis- Urethra \(diverticulum\)](#)
- [MR Urography](#)
- [MRAs](#)

- [Chest](#)
- [Chest MRA](#)
- [Chest/Abdomen/Pelvis](#)

ABDOMEN + PELVIS COMBO

Coronal HASTE/SSFSE large FOV for both abdomen and pelvis (do not include chest)

Axial HASTE/SSFSE	BOTH abdomen and pelvis
Axial HASTE/SSFSE FS	BOTH abdomen and pelvis
Axial DIFFUSION/ADC (must go to B1000)	BOTH Abdomen and Pelvis
Axial IN/OUT PHASE BH	ABDOMEN ONLY
Sagittal T2 FSE *	PELVIS ONLY
Axial T1 VIBE FS PRE BH	BOTH abdomen and pelvis

Contrast

ABDOMEN ONLY axial T1 VIBE FS arterial 20 sec

ABDOMEN ONLY axial T1 VIBE FS venous 40 sec

ABDOMEN ONLY axial T1 VIBE FS venous 70 sec

ABDOMEN ONLY axial T1 VIBE FS 3 min delay

PELVIS ONLY axial T1 VIBE FS delay following abdomen ~4min

ABDOMEN + PELVIS COMBINED Coronal T1 VIBE FS ~5 min delay

*this sagittal T2 sequence ONLY needs to be performed if there is a specific indication (female pelvic pain).

ABDOMEN- LIVER

Coronal SSFSE BH

Axial SSFSE

Axial SSFSE FS

Axial diffusion

Axial in/out

Axial LAVA FS pre

Axial LAVA FS 20/40/70

Axial LAVA FS 3 min delay

Axial LAVA FS 5 min delay

Special Situations

***HCC/Liver Treatment**

Coronal LAVA FS delay

-axial subtractions

***Cholangiocarcinoma**

Axial LAVA FS 20 minute delay

***Eovist**

Axial LAVA FS 20 min delay

ABDOMEN- Pancreas

Coronal SSFSE BH

Axial SSFSE

Axial SSFSE FS

Coronal FIESTA FS

Axial diffusion

Axial in/out

Axial LAVA FS pre

Axial LAVA FS 20/40/70

Axial LAVA FS 3 min delay

ABDOMEN- Adrenals

Coronal SSFSE BH

Axial SSFSE

Axial SSFSE FS

Axial in/out

Coronal in/out

Axial LAVA FS pre

diffusion/ADC

If contrast needed (per order or by radiologist- pheochromocytoma)

Axial LAVA FS 20/40/70

Coronal LAVA FS 3 min delay

ABDOMEN- Kidneys

Coronal SSFSE BH

Sagittal SSFSE/HASTE

Axial SSFSE

Axial SSFSE FS

Axial diffusion

Axial in/out

Axial LAVA FS pre

Axial LAVA FS 20/40/70

Axial LAVA FS 3 min delay

Coronal LAVA FS 4 minute delay

ABDOMEN- Appendix (appendicitis in pregnancy)

Coronal SSFSE BH

Axial SSFSE

Axial SSFSE FS

Sagittal SSFSE

Call rad to localize appendix/cecum and then do smaller FOV of that area

Axial T2 FS

Coronal T2 SSFSE FS

Axial FIESTA

Axial in/out phase

MRCP

Coronal SSFSE

Axial SSFSE

Axial diffusion

Coronal FIESTA FS

Axial in/out

Axial LAVA pre FS

Coronal T2 FS 3D MRCP

Coronal T2 FS Radial

Coronal SSFSE FS thin

Axial SSFSE FS thin

ABDOMEN + MRCP

Coronal SSFSE BH

Axial SSFSE

Axial SSFSE FS

Axial diffusion

Axial in/out

Axial LAVA pre

Axial LAVA 20/40/70

Axial LAVA 3 min delay

Axial LAVA 5 min delay

Coronal FIESTA FS

Coronal T2 FS 3D MRCP

Coronal T2 FS Radial

Coronal SSFSE FS thin

ABDOMEN- WITHOUT

Coronal SSFSE BH

Axial SSFSE

Axial SSFSE FS

Axial diffusion

Axial in/out

Axial LAVA FS pre

Enterography

- All enterography should be done in SUPINE position, NOT prone.

Coronal cine

Coronal SSFSE BH

Coronal FIESTA

Axial SSFSE FS

Axial T2 HASTE (NO fat sat)

Axial FIESTA

Axial diffusion

Axial LAVA pre

Coronal LAVA pre

Coronal LAVA post

Axial LAVA post

Coronal LAVA 1 min delay

Axial LAVA 1 min delay

Coronal LAVA 2 min delay

Axial LAVA 1 min delay

RECTUM STAGING MRI

Sagittal T2 HASTE/SSFSE to find tumor site. CALL RADIOLOGIST TO CONFIRM SITE AND DETERMINE SCAN PLANE ANGLED TO LOCATION OF MASS.

LARGE FOV PELVIS T2 HASTE AXIAL (Non Fat Sat)

LARGE FOV PELVIS T1 AXIAL (Non Fat Sat)

SMALL FOV ANGLED TO THE LOCATION OF THE MASS : 3mm or thinner/ no gap,

12-20cm to cover the rectum segment of concern

Sagittal, Axial oblique, Coronal oblique T2 FSE (NO FAT SAT!) VS. 3D T2 MPR thin reconstructed in axial, sagittal, coronal if scanner capable

Diffusion to B1000, ADC (? oblique axial)

Axial VIBE FS (? oblique)

sagittal, Axial oblique, coronal oblique VIBE FS GAD

LARGE FOV pelvis True Axial VIBE FS GAD delay

*** Always give rectal gel, irrespective of surgical status (e.g. colostomy), except if pt has no anal canal-rectum e.g. after APR abdominoperineal resection (as long as patient is agreeable)***

ANAL FISTULA MR

SMALL FOV LOWER RECTUM THROUGH LOW BUTTOCK SKIN ANGLED TO PLANE OF ANAL CANAL FOR ALL: 3mm / no gap, 12-20cm, CALL RADIOLOGIST IF QUESTION ABOUT COVERAGE/FISTULA LOCATION

Axial and Coronal T2 FSE

Axial and Sagittal STIR

Axial T1

Axial T1 VIBE FS

Axial, Sagittal, and Coronal T1 VIBE FS GAD

PROSTATE MRI

LARGE FOV pelvis T1

SMALL FOV SEQUENCES (TRUE AXIAL): 3 mm or thinner/ no gap, 12-20cm to cover entire prostate and seminal vesicles

Axial, Sagittal, Coronal T2 FSE (NO FAT SAT!)

Diffusion to at least B1500

ADC map

Axial VIBE FS

Axial VIBE FS GAD dynamic (immediate scanning at injection, ~7sec/acquisition, for 2 min)

PENILE OR TESTICLE/SCROTUM MRI

POSITIONING: Patient supine w/ towel between upper thighs to elevate scrotum. Dorsiflexed penis placed vertically against midline anterior abdominal wall & taped to prevent motion. Scan plane angled to position of the penis. Image penis through scrotum. 3/5 in. surface coil

Axial, sagittal, coronal T2 FSE: **small FOV 16 cm (see fig)**

- in plane of penis (if indication is penile) or
- regular plane (if indication is testicle)

Axial T2 HASTE FS small FOV 16 cm

Axial T1; wide FOV 32-34 cm

DWI to B1000, ADC; wide FOV 32-34 cm

Axial T1 VIBE FS; wide FOV

Axial, Sag T1 VIBE FS GAD; wide FOV

If history is TRAUMA then add:

Sagittal T2 FS small FOV 16 cm

Axial T1 IN/OUT of phase

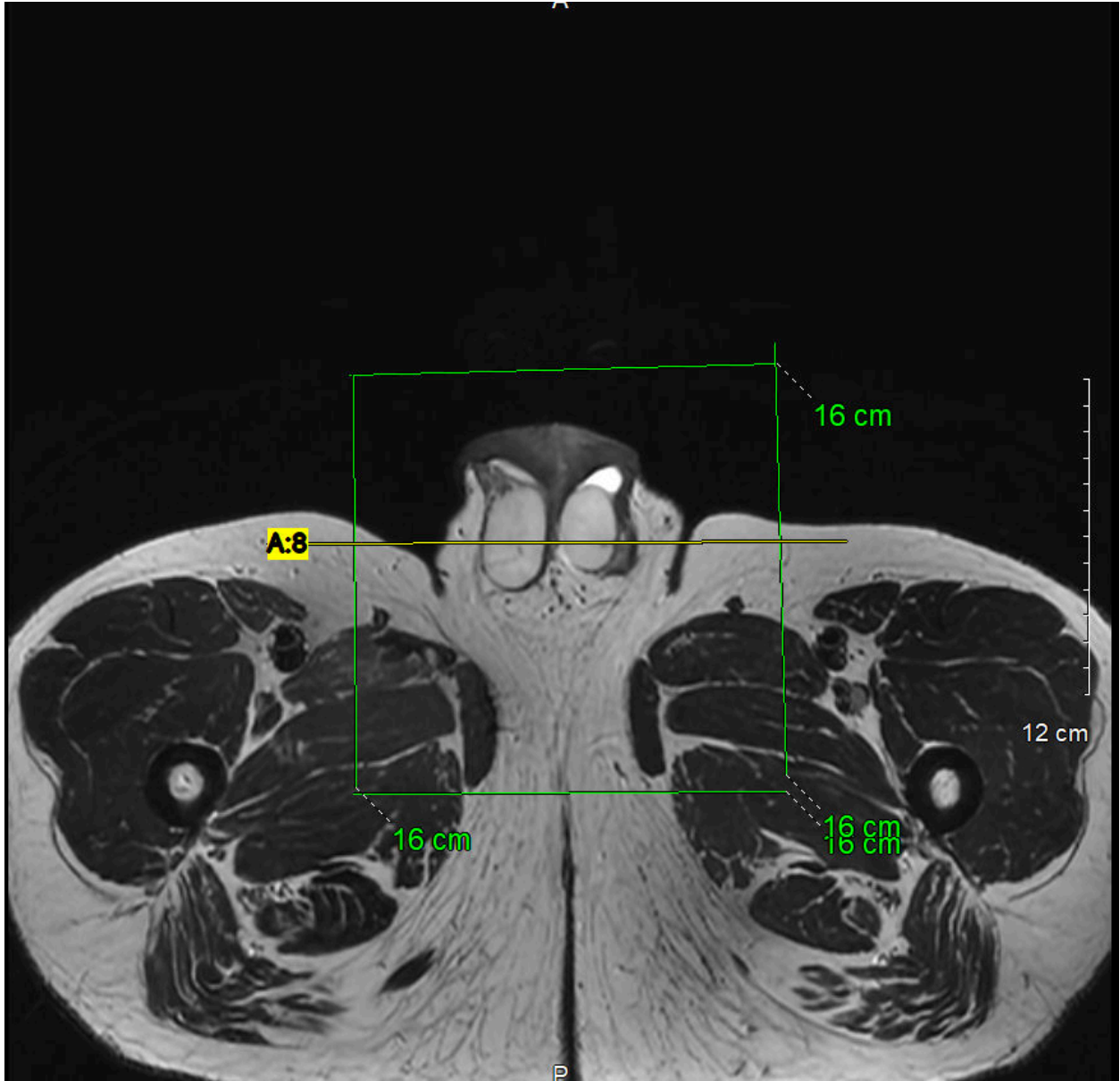

Fig. 16 cm FOV should include only the area in the green square: this axial T2 FSE is too wide FOV and thus the testicular lesion can be too small to visualize.

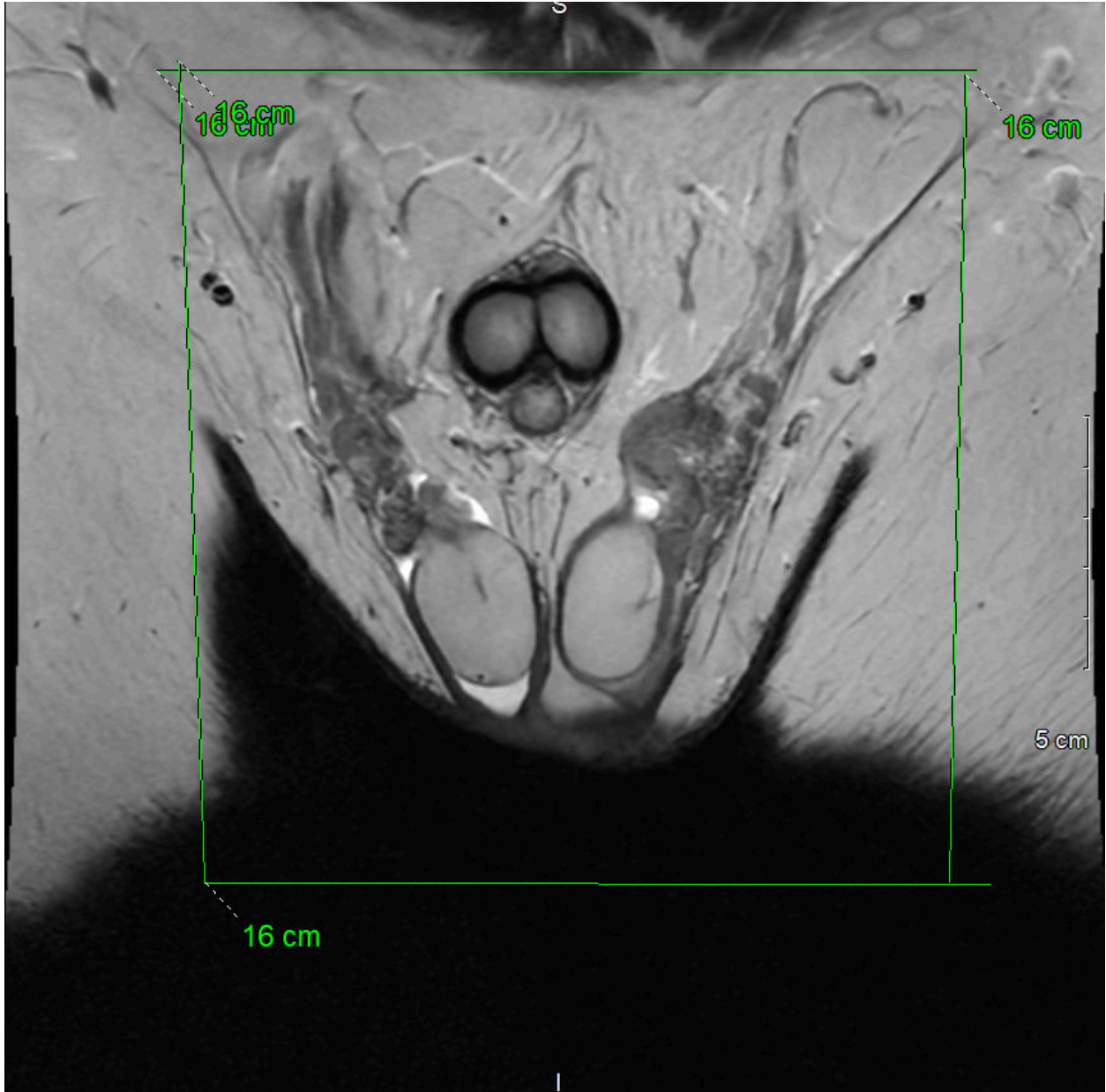

Fig. This coronal T2 small FOV is better but still too wide; need to still decrease FOV to 16 cm.

Routine pelvis (male or female)

If indication is endometriosis: Add T1 fat sat axial small FOV and T2 axial non-fat sat pre-contrast small FOV for MR pelvis (small FOV should be coverage similar to prostate MRI)

coronal T2 HASTE

axial T2 HASTE

axial T2 HASTE FS

axial T1 TSE

axial diffusion

axial T2 TSE

sagittal T2 TSE

coronal T2 TSE

axial VIBE FS pre

axial VIBE FS post

coronal VIBE FS post

sag VIBE FS post

Pelvis: placenta

Happens rarely, but needs good quality as stakes are super high.

- **coronal T2 HASTE and True-FISP/FIESTA**
- **Sagittal T2 HASTE and True-FISP/FIESTA**
- **Axial T2 HASTE and True-FISP/FIESTA**
- **LAVA/VIBE fat sat axial**
- **LAVA/VIBE fat sat sagittal**
- **DWI axial + Sagittal**

Notes: Plz put sat band on anterior abdominal wall if motion is bad.

Please call a radiologist to see if any sequence needs to be repeated at or during the study before finishing the study.

Pelvis – fibroids

Sag T2 TSE

Axial T2 TSE- oblique to uterus

Coronal T2 TSE- oblique to uterus

Axial T2 HASTE

Axial T2 HASTE FS

Axial T1 TSE

Axial diffusion

Axial VIBE FS pre

Sagittal VIBE FS post – 15 seconds, 1 min, 2 min

Coronal VIBE FS post

Axial VIBE FS post

Pelvis- Cervical, Vaginal, Endometrial Cancer

Vaginal gel for all GYN cancer (cervical or vaginal or endometrial cancer)

Sagittal T2 HASTE/SSFSE to find site of interest (cervix, vagina, endometrium).
Angle scan plan to the specific area/mass. Please call radiologist if any questions.

LARGE FOV PELVIS T2 HASTE

LARGE FOV PELVIS T1

SMALL FOV ANGLED TO THE LOCATION OF THE MASS : 3mm or thinner/ no gap,
cover area of concern

Axial, Sagittal, Coronal T2 FSE (NO FAT SAT!)

Diffusion/ADC (with gel in place, might need higher B value to avoid T2 shine
through e.g. B1200 or B1400 - can be acquired or synthetic high B value)

Axial VIBE Fat sat precontrast
Axial, sagittal, coronal VIBE FS GAD

LARGE FOV pelvis Axial VIBE FS GAD delay

Pelvis: Pelvic floor dysfunction or defecogram

Pelvic Congestion

Pelvic Congestion:1.5T
-coverage: abdomen (above renal vessels + pelvis combined)

Sag HASTE
Cor HASTE
Ax HASTE
Ax TRUFI
Sag TRUFI

Ax VIBE FS

Ax TOF 2D Pelvis

COR TWISTttf (start scan at same time as injection, every 6 seconds for 2 minutes-
full venous phase)

Ax VIBE FS 3 min Delay

Urethra:

Large FOV T2 HASTE AXIAL Pelvis

14cm FOV 3mm, 0 gap: Axial, Sagittal, Coronal T2 FSE

Axial T1 VIBE pre

Axial, Sagittal, Coronal T1 VIBE post gad

Axial diffusion

MR Urography

-vigorous oral prehydration as soon as pt arrives; Urinary bladder needs to be optimally distended for this study; if bladder NOT full on localizer, then encourage more drinking water/fluid & wait for 10-15 mins.

3 plane localizer abdomen/pelvis

Coronal SSFSE abdomen/pelvis

Axial T2 A/P (non Fat sat)

Axial RT FS FSE T2 A/P

Axial 3D FS GRE precontrast ABDOMEN & PELVIS

Axial and coronal 3D FS GRE postcon ABDOMEN (20 seconds, 45s, 5 min)

Axial postcon pelvis (5 min delay)

Opposed phase axial abdomen

Axial abdomen post-processed

Axial diffusion abdomen & pelvis

Coronal 3D Nav (MRCP type) kidneys and ureters & bladder (plz make every effort to include bladder, can sacrifice diaphragm, liver dome)

Noncontrast fast for obstruction

Axial T1 A/P

Axial SSFSE A/P

Coronal 3D Nav (MRCP type) kidneys and ureters

MRA

1. Renal MRA

Axial and Coronal HASTE

Axial and Coronal TRUFI

Coronal 3D MRA FS Post Con (arterial)

Axial VIBE FS post con

Additional MRV Sequence: 3 mins post con Coronal 3D MRA

2. Mesenteric MRA

Axial and Coronal HASTE

Axial and Coronal TRUFI

Sagittal 3D MRA Post Con (arterial)

Axial VIBE FS post con

Additional MRV Sequence: 3 mins post con Sagittal 3D MRA

3. AAA MRA

Axial and coronal HASTE

Axial and coronal TRUFI

Coronal 3D MRA FS post con (arterial)

Axial VIBE FS post con

Coronal 3D MRA FS (3 minutes post)

Chest

Chest MRA

Axial and Coronal HASTE

Axial and Coronal TRUFI

Oblique Sagittal 3D MRA Post Con. "Candy Cane Aorta" plane. Obliqued to the direction of the aorta arch.

Axial VIBE FS post con

Additional MRV Sequence: 90 seconds post con Coronal 3D MRA

Chest MR

Axial and Coronal HASTE

Axial and Coronal TRUFI

Axial T1 VIBE Precontrast

Axial T1 in and out of phase

Axial Diffusion

Axial Postcontrast T1 VIBE

If indication is:

- thymus-related or anterior mediastinal lesion→ be sure to get good quality out and in phase on axial and sagittal plane small FOV
- mediastinal cyst→ be sure to get axial T2 fat sat and axial T2 non fat sat (to see cystic nature and also to detect any fat)
- chest pain (nonspecific)--> be sure to get axial T2 fat sat or STIR (to see edema or inflammation).

Chest/Abdomen/Pelvis

Coronal SSFSE- chest

Coronal SSFSE- A/P

Axial SSFSE- CAP

Axial SSFSE FS- CAP

Axial diffusion- abdomen

Axial in/out- chest/abd

Axial LAVA FS pre- CAP

Axial LAVA FS 20/40/70- abdomen

Axial LAVA FS chest

Axial LAVA FS 3 min delay- abdomen

Axial LAVA FS delay- pelvis

Axial FIESTA if non-con